El cos humà:

Aparell locomotor

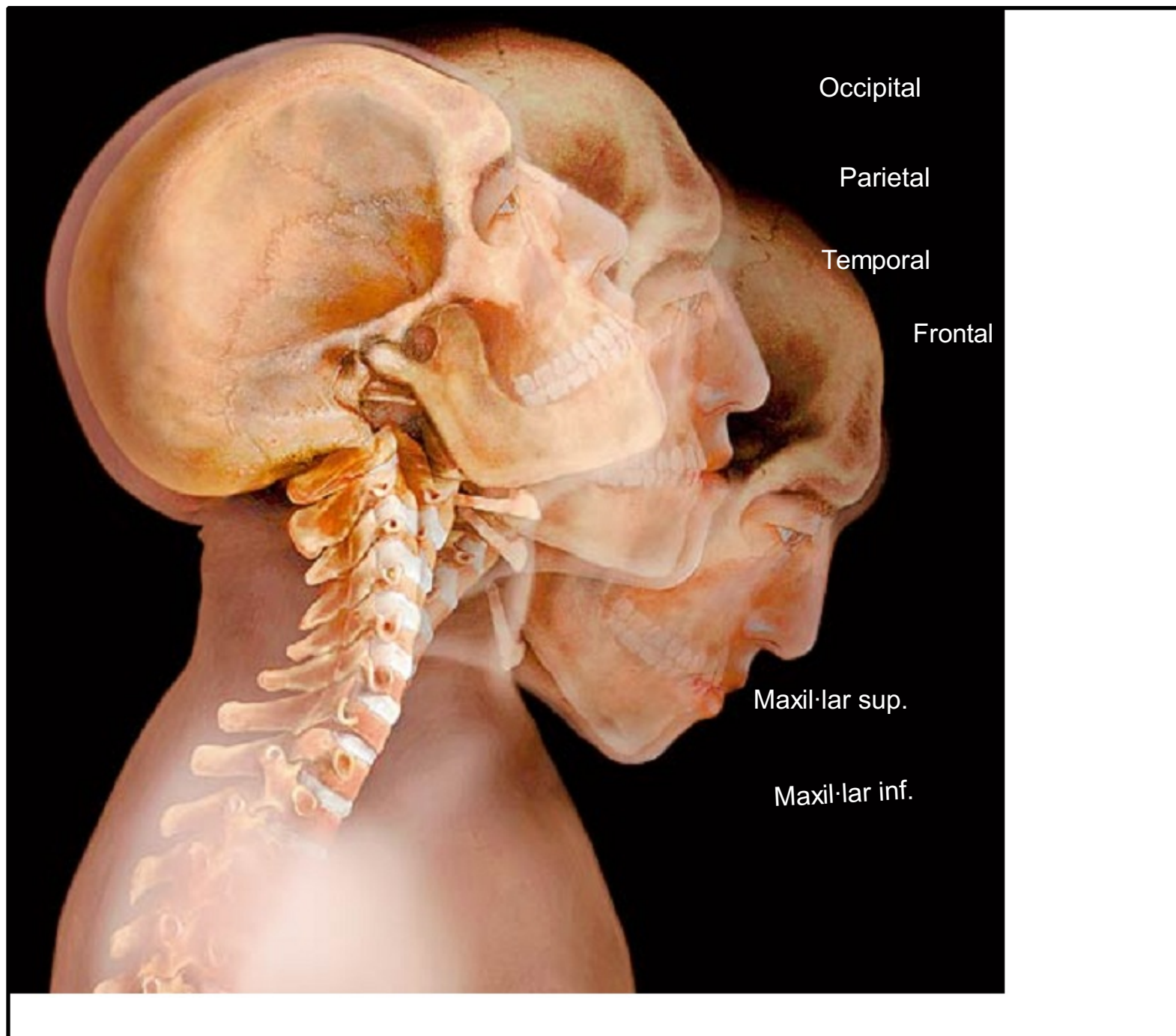

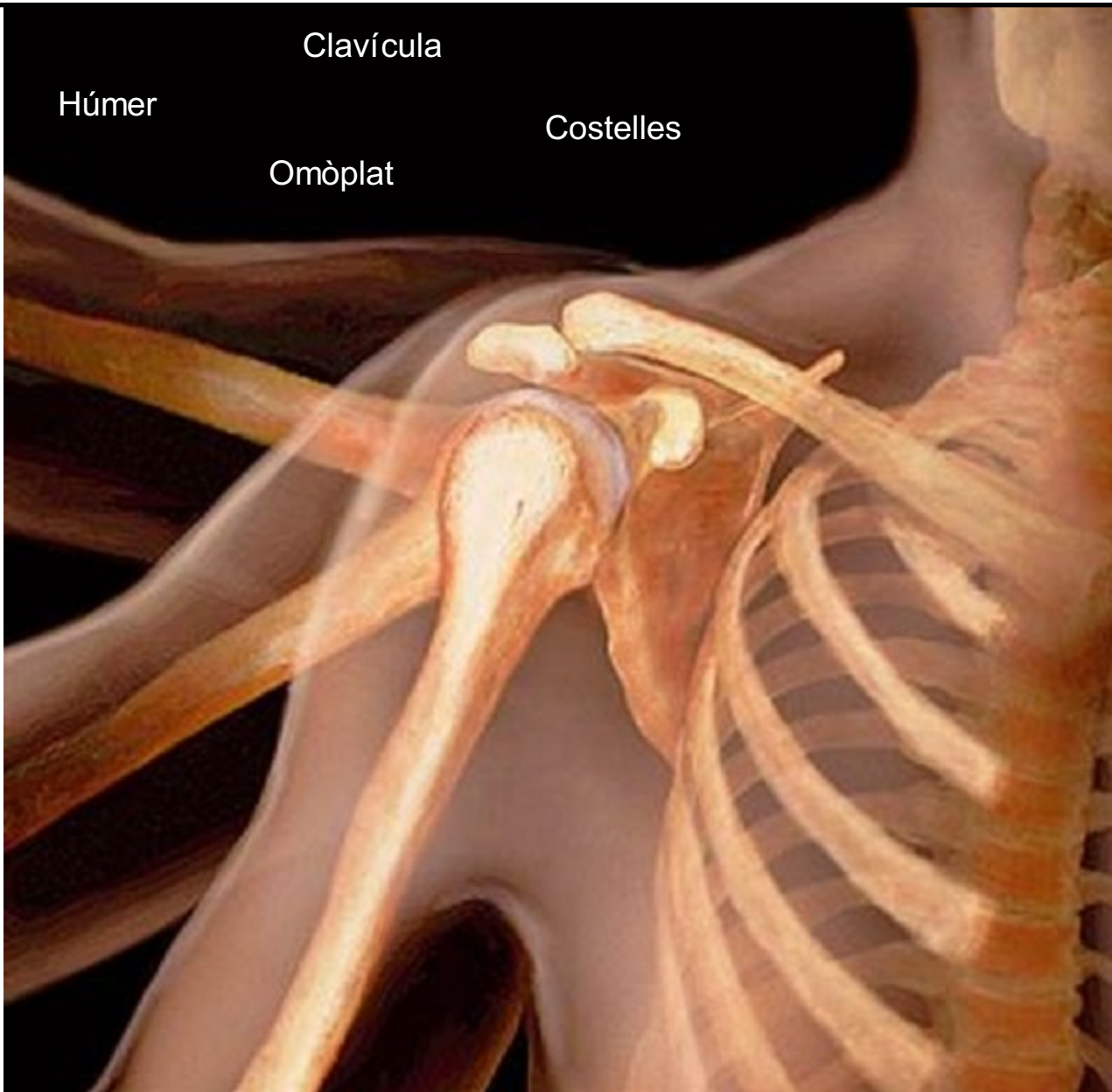

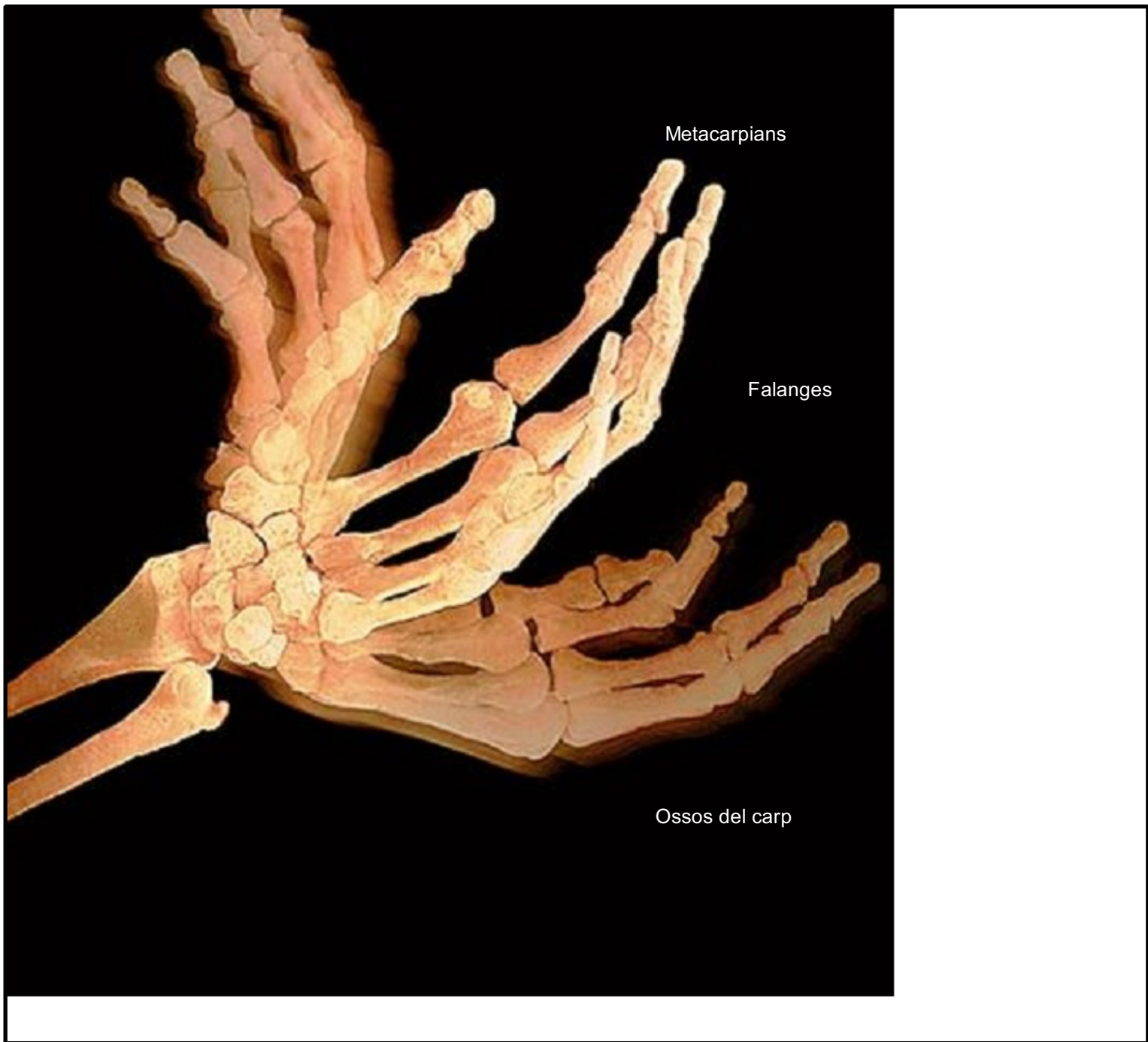

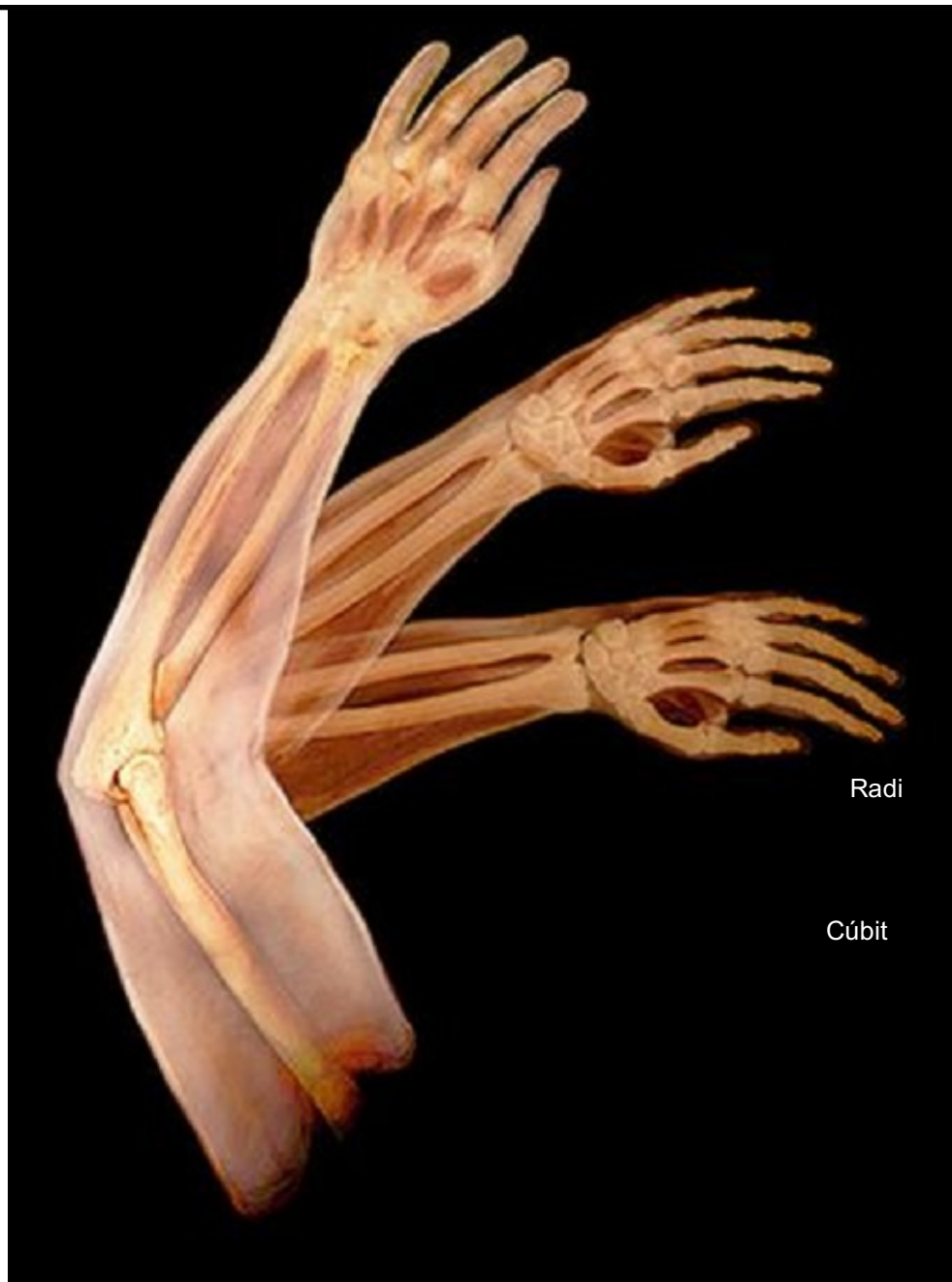

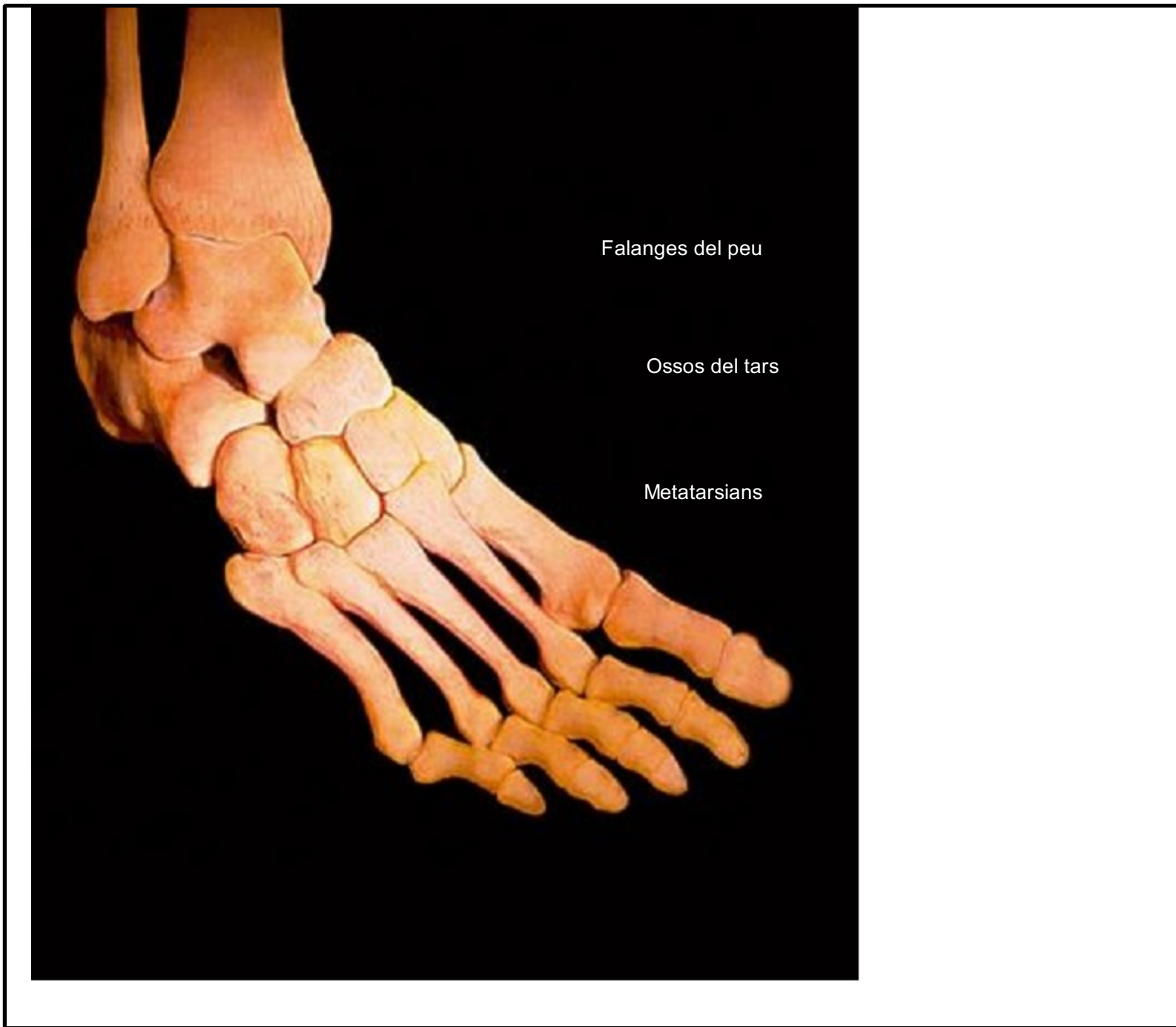

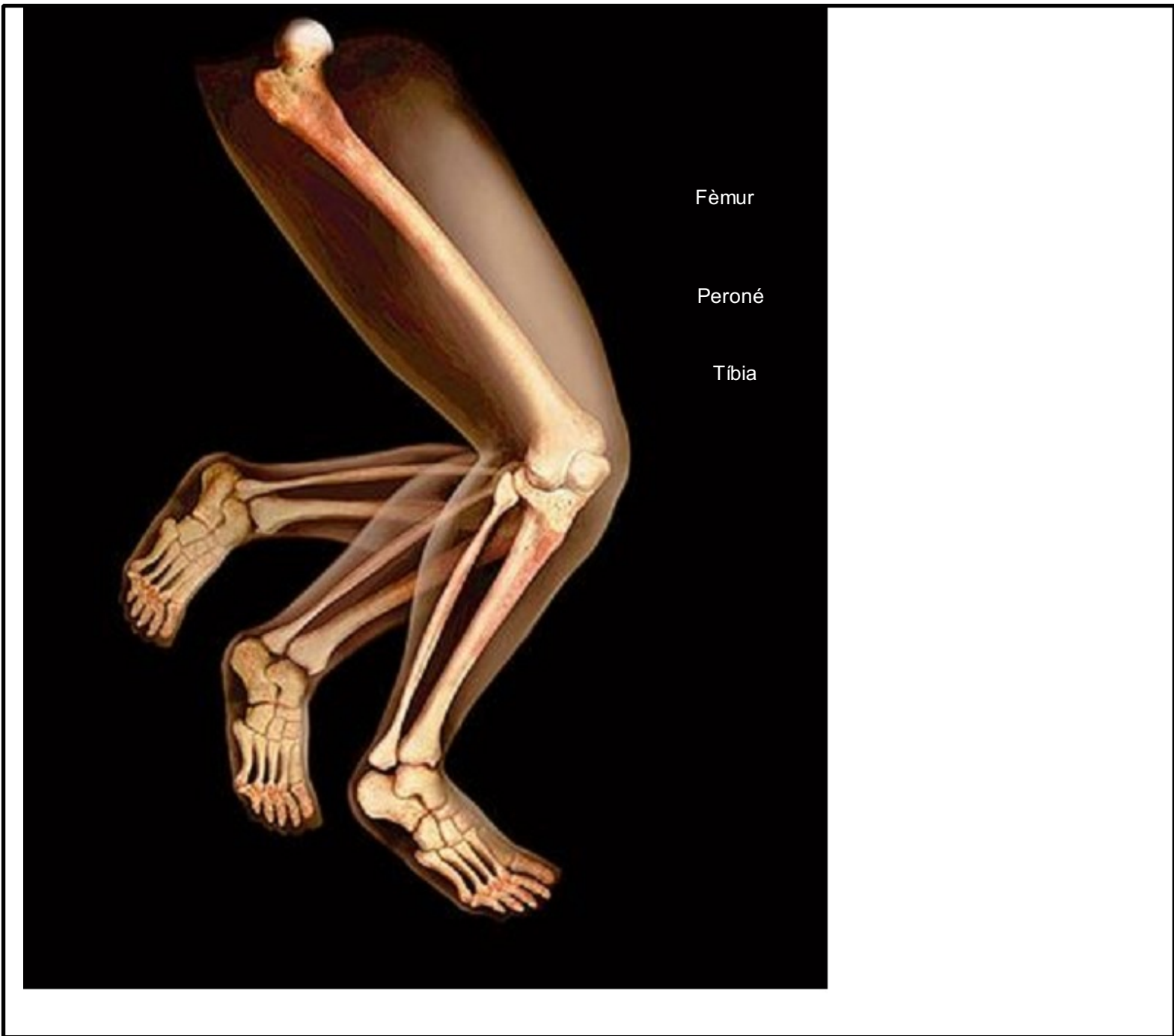

Títol: feb 8 - 14:05 (pàgina 7 de 10)



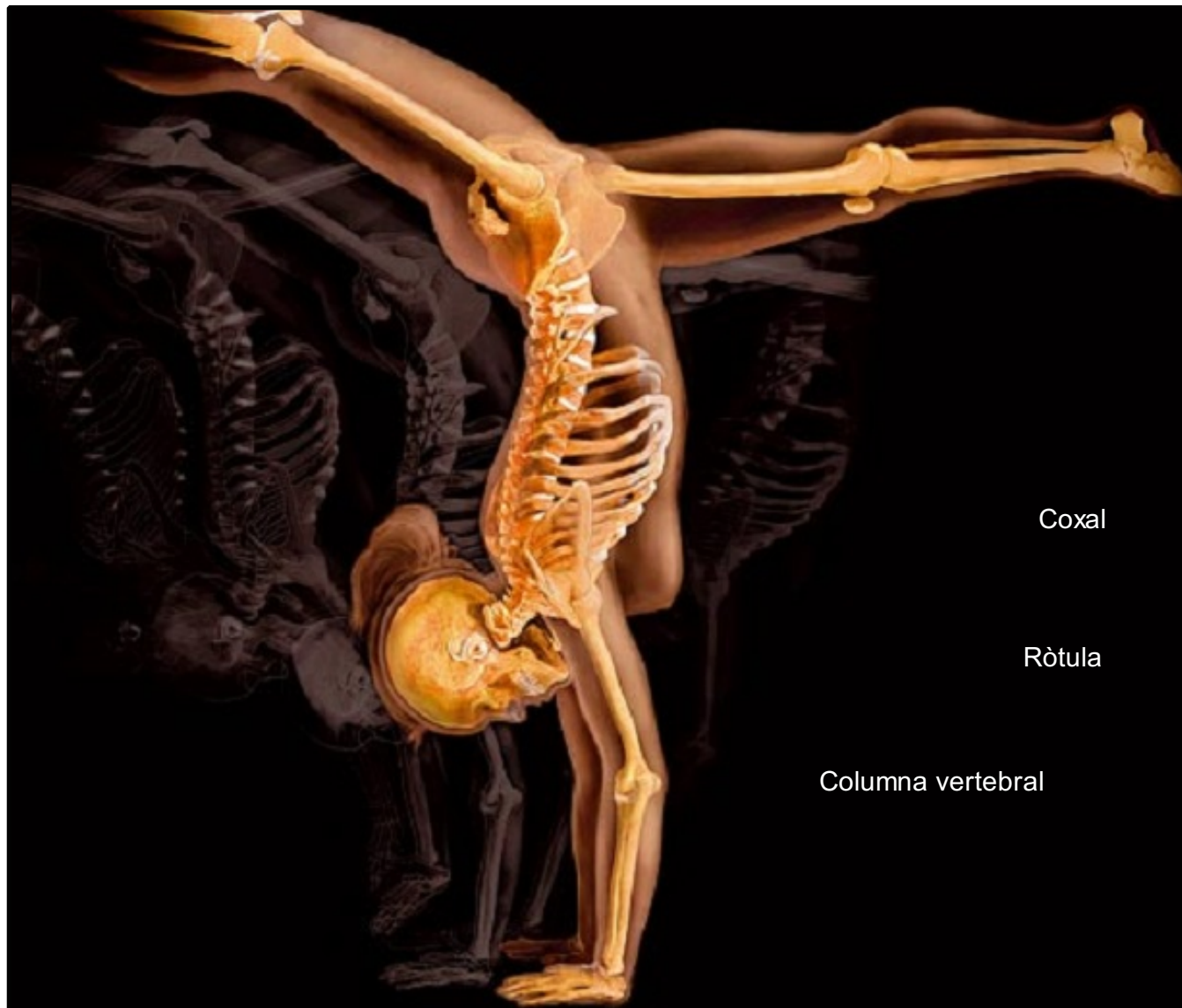

Coxal

Ròtula

Columna vertebral



